



Fig 1

# Non-responding wounds



FIG 2



FIG 3

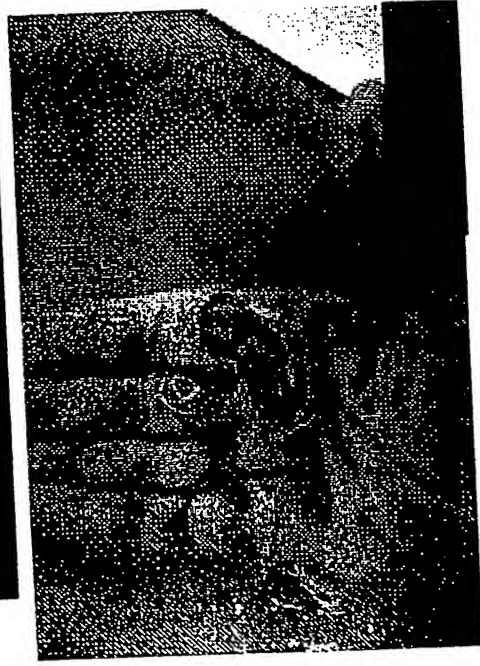

FIG 4

FIG 5



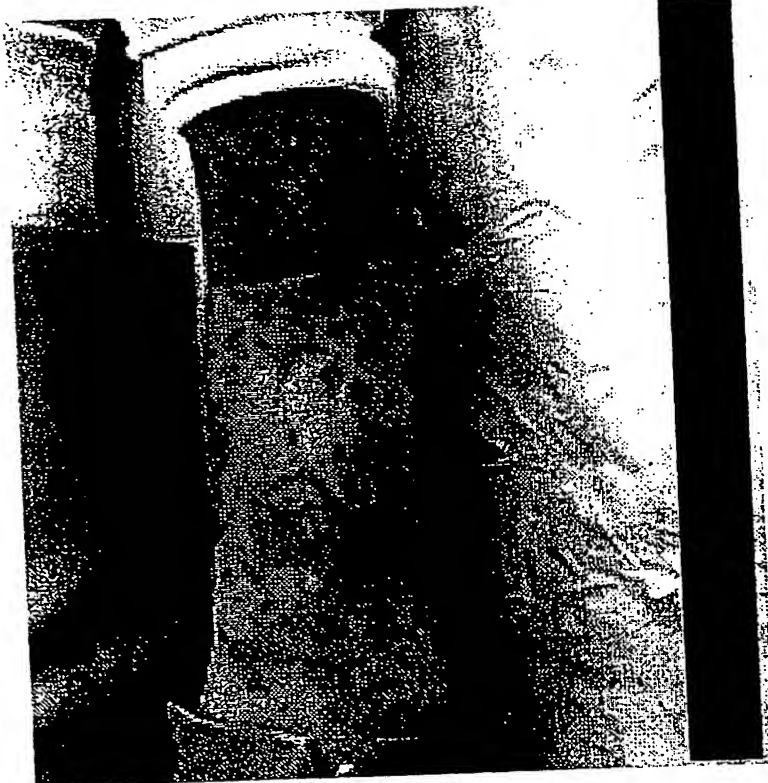

FIG 7

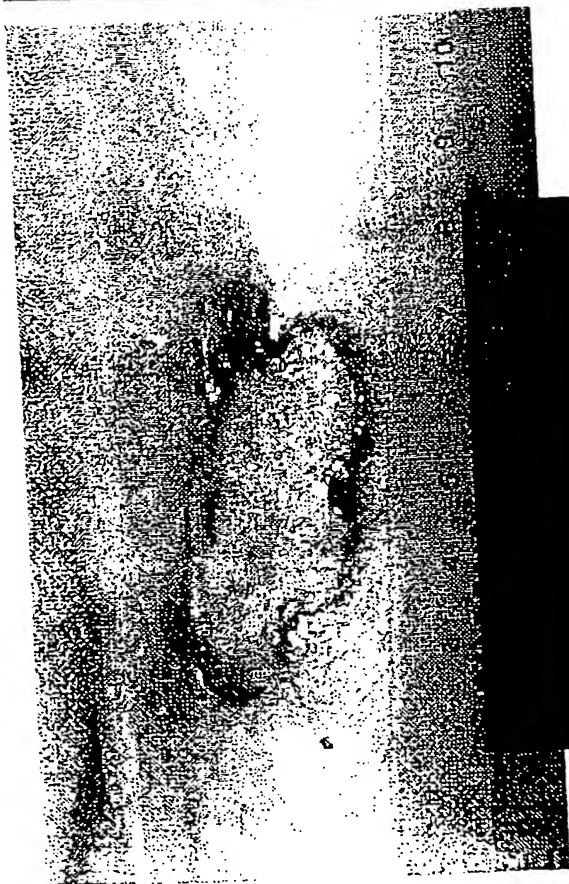

FIG 6



FIG 8

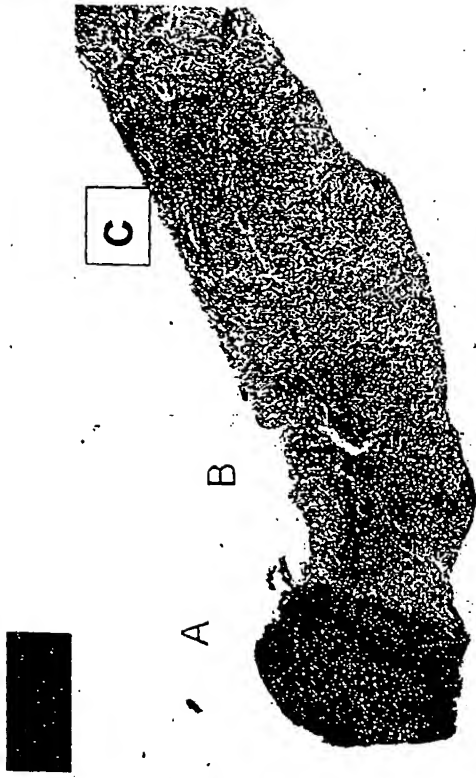

FIG 9

Top end consists of a broad fibrin layer with necrotic cellular debris (A)

Adjacent there is a rather broad zone with breakdown of matured collagen and inflammation (B)

Toward the bottom the inflammation declines (C)

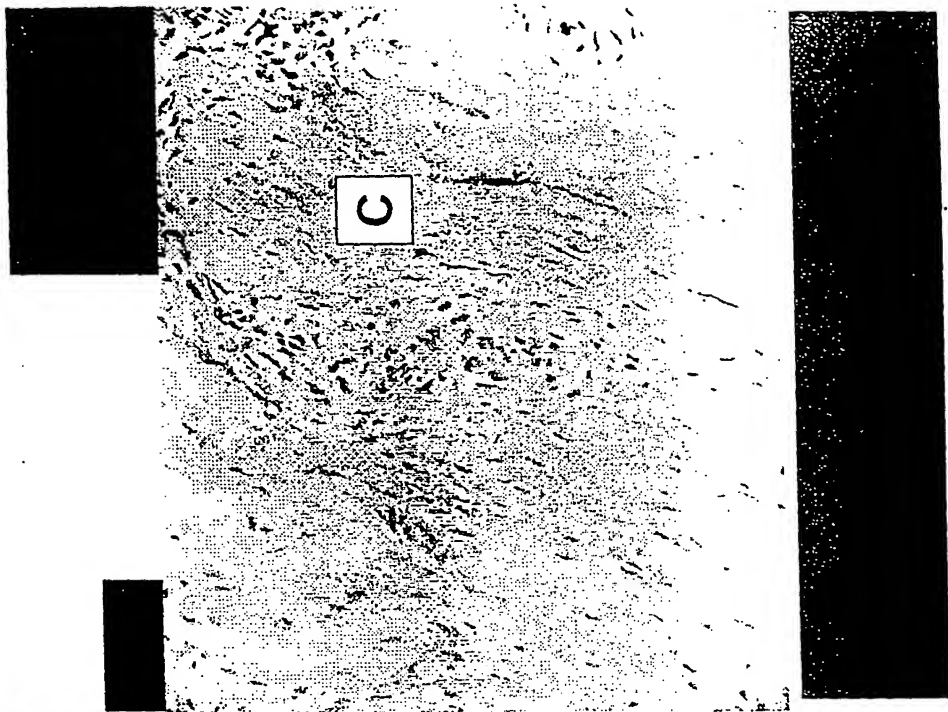

Fig 11

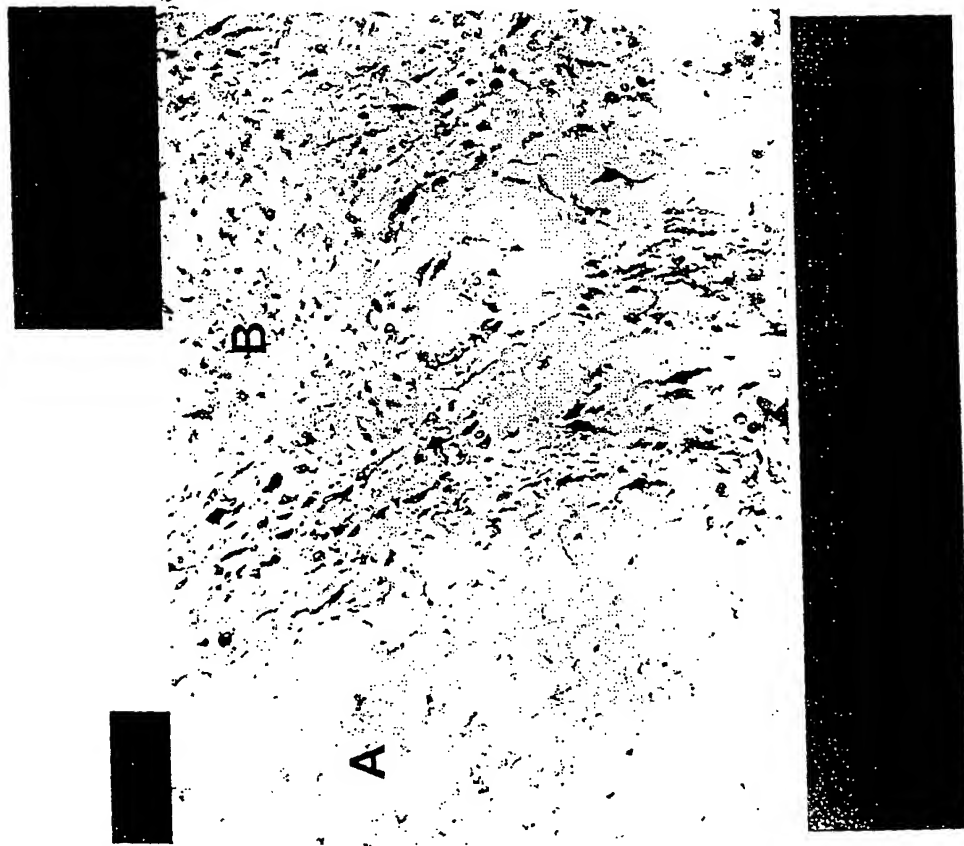

Fig 10

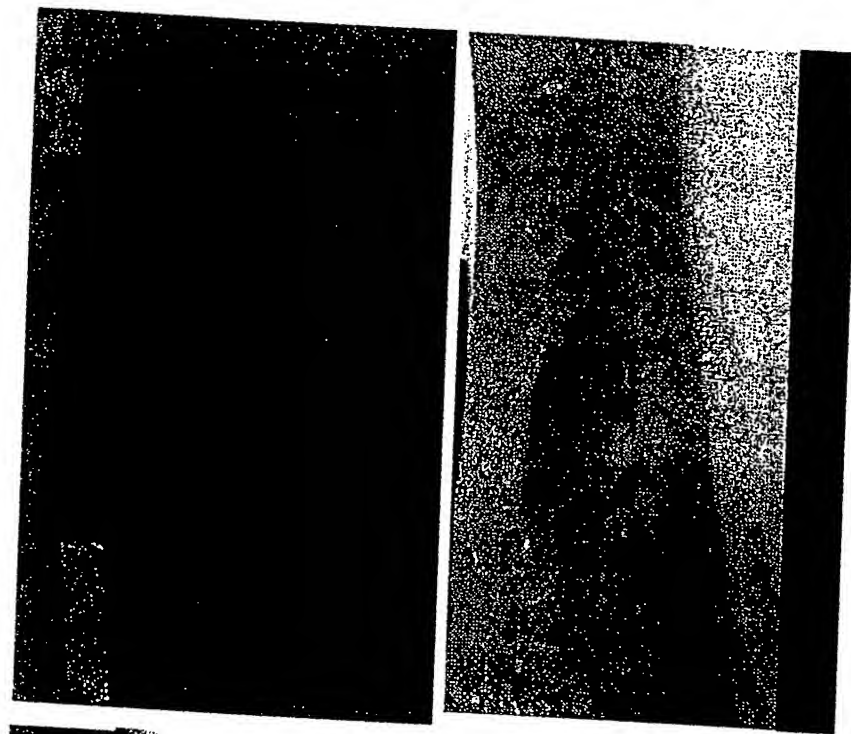

Fig 13

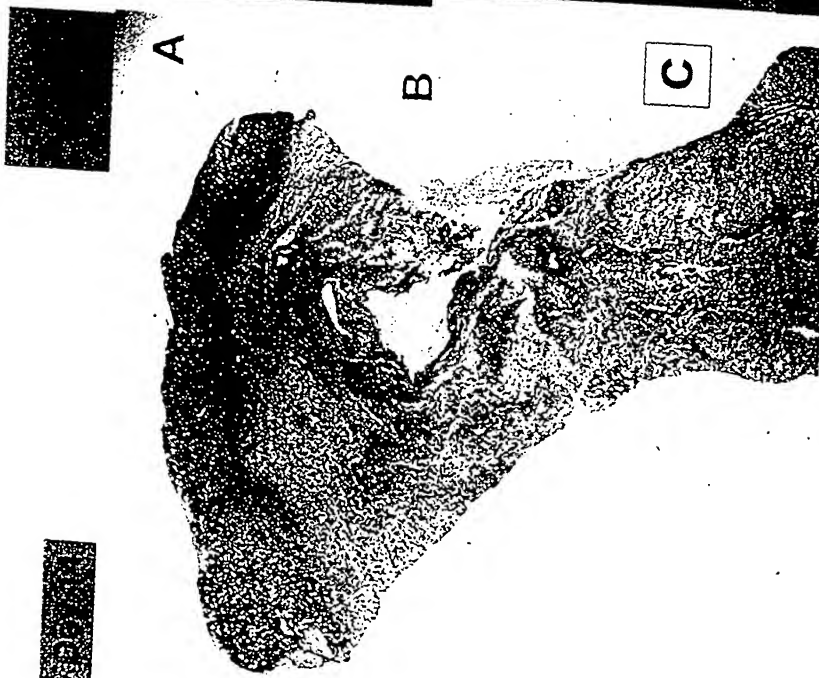

Fig 12

Fig 14





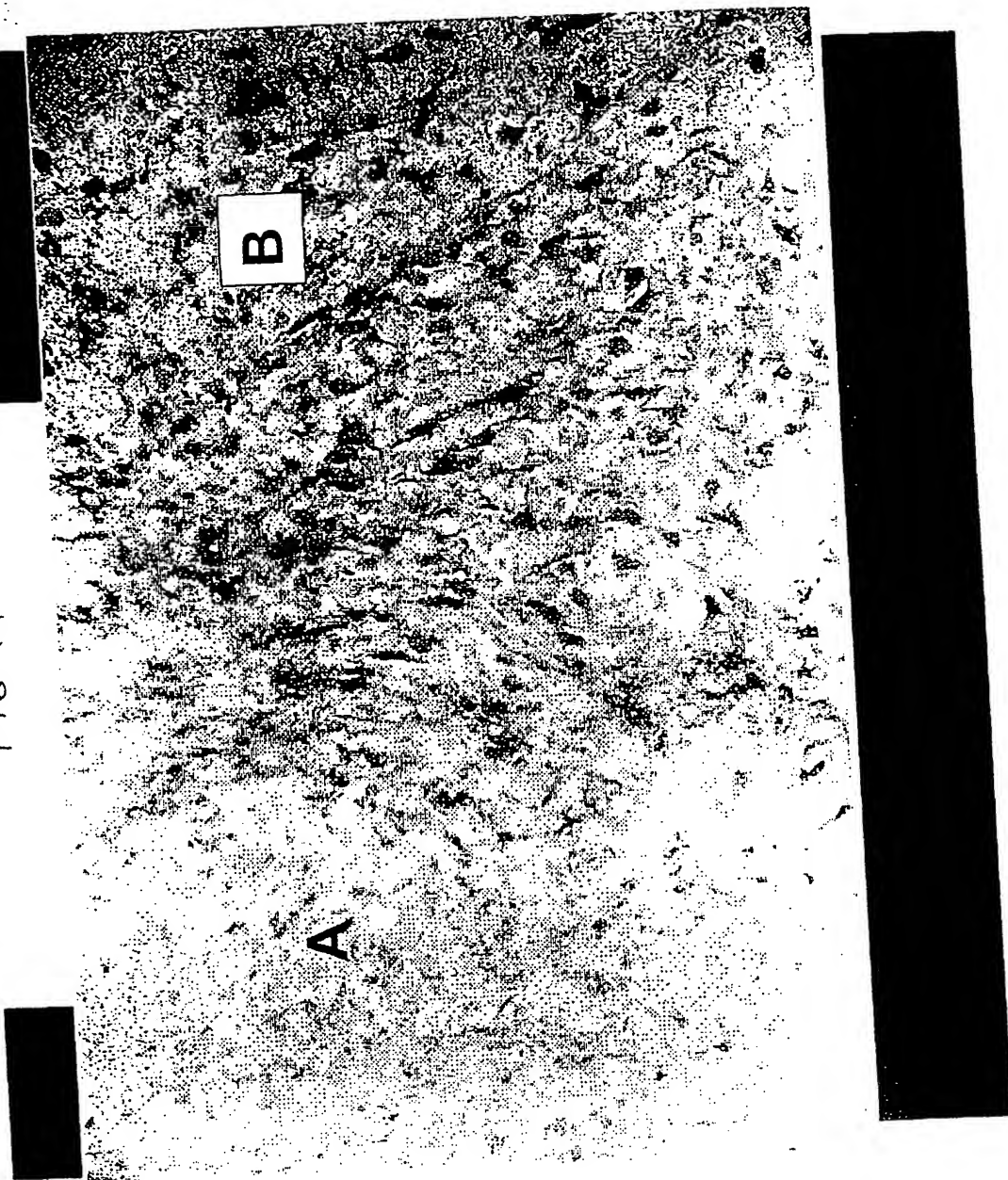

16

Fig 15

Fig 16



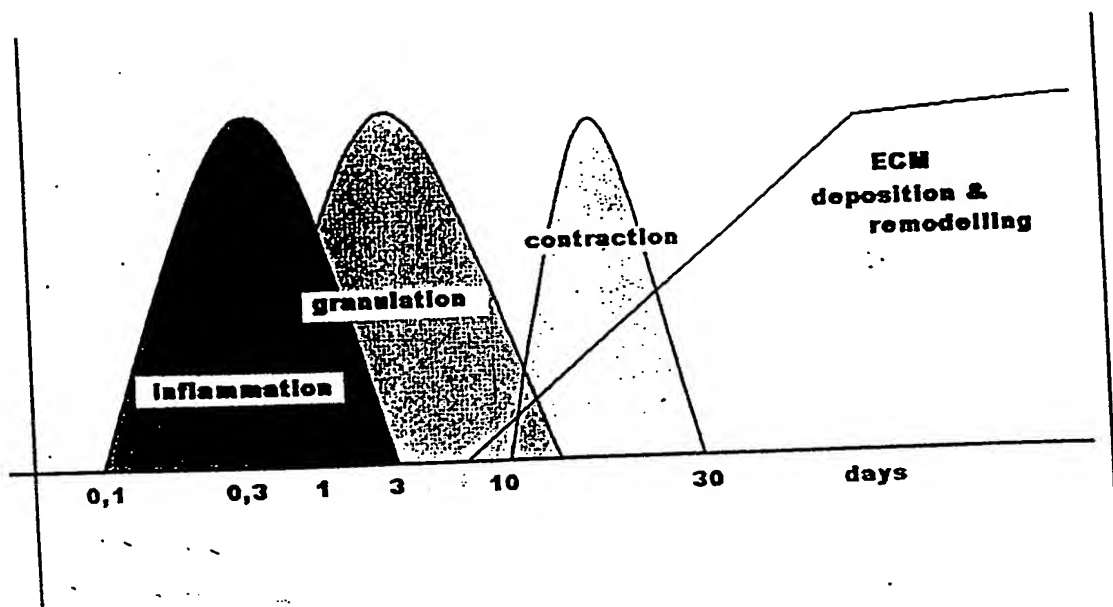

FIG 17

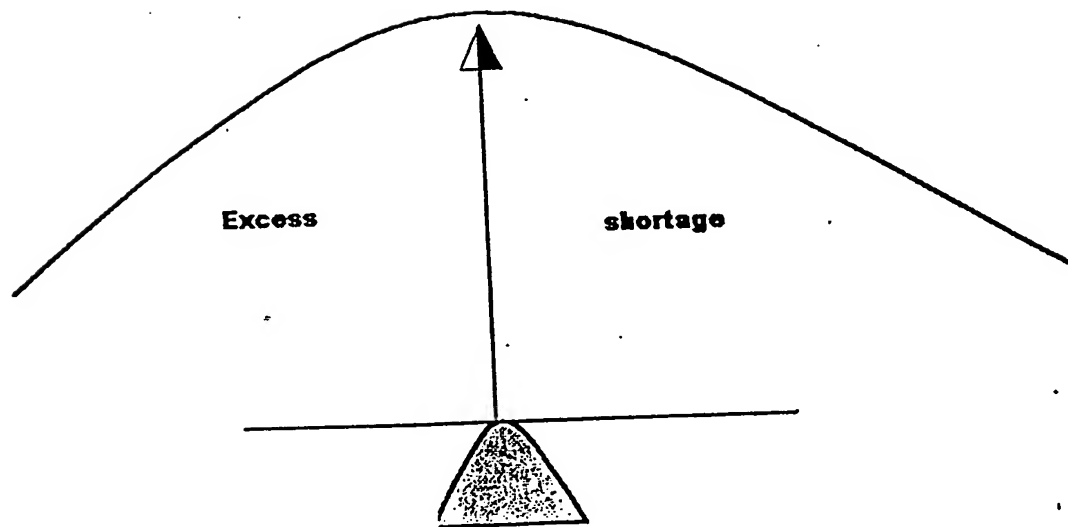

FIG 18

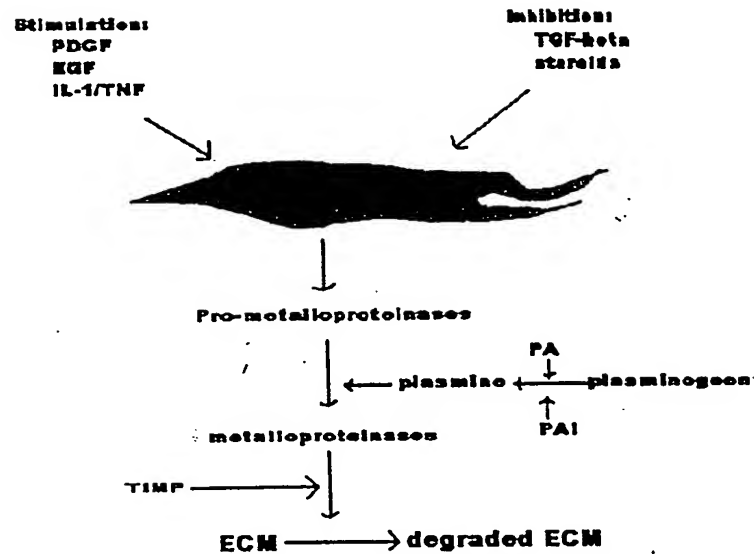

Fig 19

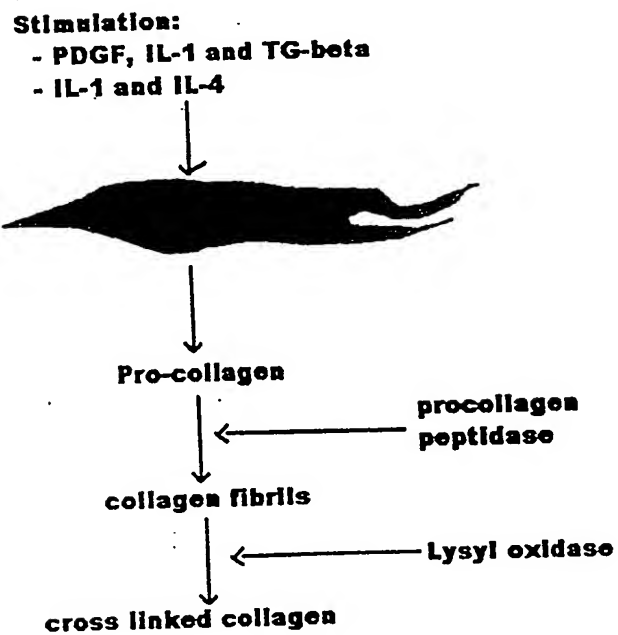

Fig 20